

Journal of Biomedical Optics

SPIEDigitalLibrary.org/jbo

Early monitoring of cerebral hypoperfusion in rats by laser speckle imaging and functional photoacoustic microscopy

Hui Wang
Xiaoquan Yang
Zhen Wang
Zilin Deng
Hui Gong
Qingming Luo

Early monitoring of cerebral hypoperfusion in rats by laser speckle imaging and functional photoacoustic microscopy

Hui Wang,^{a,b} Xiaoquan Yang,^{a,b} Zhen Wang,^{a,b} Zilin Deng,^{a,b} Hui Gong,^{a,b} and Qingming Luo^{a,b}

^aHuazhong University of Science and Technology, Britton Chance Center for Biomedical Photonics, Wuhan National Laboratory for Optoelectronics, 1037 Luoyu Road, Wuhan 430074, China

^bHuazhong University of Science and Technology, Key Laboratory of Biomedical Photonics of Ministry of Education, 1037 Luoyu Road, Wuhan 430074, China

Abstract. Because cerebral hypoperfusion brings damage to the brain, prevention of cerebrovascular diseases correlative to hypoperfusion by studying animal models makes great sense. Since complicated cerebrovascular adaptive changes in hypoperfusion could not be revealed only by cerebral blood flow (CBF) velocity imaging, we performed multi-parameter imaging by combining laser speckle imaging and functional photoacoustic microscopy. The changes in CBF, hemoglobin oxygen saturation (SO₂), and total hemoglobin concentration (HbT) in single blood vessels of ipsilateral cortex were observed during transient cerebral hypoperfusion by ligating the unilateral common carotid artery in rats. CBF, SO₂, and HbT, respectively, decreased to 37 ± 3%, 71 ± 7.5%, and 92 ± 1.3% of baseline in 6 s immediately after occlusion, and then recovered to 77 ± 4.8%, 84 ± 8%, and 96 ± 2% of baseline in 60 s. These parameters presented the decrease with different degree and the following recovery over time after ligation, the recovery of SO₂ lagged behind those of CBF and HbT, which had the similar response. The results demonstrated that complete monitoring of both cerebral hemodynamic response and oxygen metabolic changes occurred at the earliest period of cerebral hypoperfusion was possible by using the two image modalities with high temporal and spatial resolution. © 2012 Society of Photo-Optical Instrumentation Engineers (SPIE). [DOI: [10.1117/1.JBO.17.6.061207](https://doi.org/10.1117/1.JBO.17.6.061207)]

Keywords: laser speckle imaging; functional photoacoustic microscopy; blood flow velocity; hemoglobin oxygen saturation; total hemoglobin concentration.

Paper 11432SS received Aug. 10, 2011; revised manuscript received Oct. 9, 2011; accepted for publication Nov. 4, 2011; published online May 7, 2012.

1 Introduction

Cerebral hypoperfusion is often induced by hypovolemia, artery stenosis, atherosclerosis, etc., and results in a deficiency of oxygen needed in cerebral metabolism. It brings damage to the brain with different severity by causing ischemia of neural cells, such as impairment of working memory and gait performance, ocular ischemic syndrome, white matter lesions, cognitive dysfunction, and so on.^{1–6} Studies indicate that cerebral hypoperfusion often comes along with stroke, Alzheimer's disease (AD), and vascular dementia (VD),^{7–9} which threaten our lives due to the high mortality and disability rate. Therefore, early monitoring of the hypoperfusion and prophylactic treatment are important.

The previous measurements of cerebral blood flow (CBF) in chronic cerebral hypoperfusion showed that the changes in CBF could be divided into three phases: acute ischemia phase, chronic oligemia phase, and restitution phase.^{10–12} In acute ischemia phase, temporal (several minutes or more) occlusion of ipsilateral or bilateral common carotid artery (CCA) can induce transient cerebral hypoperfusion. Some studies reported that CBF velocity decreased to minimum in several seconds and recovered to baseline within several minutes in transient cerebral hypoperfusion in rats using laser Doppler Flowmetry (LDF).^{13,14} Other studies showed that hemoglobin oxygen saturation (SO₂) or hemoglobin oxygenation decreased in several seconds immedi-

ately after the CCA occlusion using near-infrared spectroscopy (NIRS) or diffuse optical tomography (DOT).^{15–17} These aforementioned techniques have the potential to detect cerebral hypoperfusion at the early stage by monitoring rapid hemodynamic response or oxygen metabolism changes. However, due to the low spatial resolution of these techniques, they could only measure the average CBF or hemoglobin oxygenation changes in small areas or volumes instead of the changes in a single blood vessel, so they could not obtain accurate parameter values. Another group successfully performed dynamic observations of hemodynamic response and oxygen metabolism changes in the cortex induced by acute ischemia using laser speckle imaging (LSI) and multispectral reflectance imaging with high spatio-temporal resolution,¹⁸ nevertheless, the monitoring was short of depth information. Dysfunction of brain or necrosis of brain tissue caused by cerebral hypoperfusion could be avoided if complete detection and timely treatment are performed, especially in critical brain traumatic patients. A fast and complete detection of hypoperfusion can be used to determine whether blood transfusion is needed.¹⁹ Therefore, a complete three dimensional (3D) imaging monitoring with high spatio-temporal resolution is needed to perform early detection of cerebral hypoperfusion.

The newly developed LSI is an optical technique for full field imaging of blood flow velocity without scanning.^{20–22} The blood flow velocity of the cerebral cortex is obtained with LSI with high spatial and temporal resolution, which exhibits great advantages in the study of physiological and pathological

Address all correspondence to: Xiaoquan Yang, Huazhong University of Science and Technology, Britton Chance Center for Biomedical Photonics, Wuhan National Laboratory for Optoelectronics, 1037 Luoyu Road, Wuhan 430074, China. Tel: +86 2787792247; E-mail: yangxiaoquan@gmail.com

dynamic changes of brain blood circulation.^{23–27} Functional photoacoustic microscopy (fPAM) is a hybrid imaging technique that combines high optical absorption contrast and low ultrasonic scattering in biological tissues, and can image microvessels and cells with high resolution.^{28–33} The parameters such as SO_2 and total hemoglobin concentration (HbT) of the cerebral cortex can be acquired from multiwavelength measurements by fPAM without exogenous contrast agents.^{34–37} Based on the detection of time-resolved ultrasonic waves, the depth information of the blood vessels in the cerebral cortex can be obtained. By combining these two techniques, it is possible to implement imaging monitoring of CBF, SO_2 , and HbT in single blood vessels at different depths in the cerebral cortex with high temporal resolution. So it holds the potential in the complete assessment of hemodynamic and metabolic changes that occurred at an early time in cerebral hypoperfusion, which makes early detection of cerebral hypoperfusion possible.

In this paper, we made transient cerebral hypoperfusion models in rats by ligation of unilateral common carotid artery (UCCA), LSI, and fPAM were utilized to monitor changes in CBF, SO_2 , and HbT in cortex blood vessels with high spatio-temporal resolution before and after ligation of UCCA. A complete study in both cerebrovascular hemodynamic responses and brain tissue oxygen metabolic changes in transient cerebral hypoperfusion was performed.

2 Materials and Methods

2.1 LSI and fPAM System

The schematic of our fPAM system is shown in Fig. 1(a). In brief, the system consists of a tunable dye laser (Cobra-Stretch, Sirah), a computer controlled scanner integrated with dark-field

illumination and high-frequency ultrasonic detection, and a digital oscilloscope.²⁹ The photoacoustic signals from the ultrasonic transducer were sampled by the digital oscilloscope, which was triggered by synchronized pulses produced by a fast photodiode. Simultaneously, the synchronous pulses from the digital oscilloscope were sent to the motion controller to transmit the command to the scanner, the raster scan across the x - y plane was performed. To realize multi-wavelength fPAM, the wavelength of laser should be synchronously tuned in scanning. Another photodiode was used to monitor fluctuation of the deposition of laser energy, and the incident laser energy density on the sample surface is about 8 mJ/cm^2 , which is well within the ANSI safety standard (20 mJ/cm^2) in the spectral regions used here. The measured lateral and axial resolution are 45 and $15 \mu\text{m}$, respectively. The maximum imaging depth in chicken breast tissue is 3.1 mm .

In our previous works, we designed a LSI system and obtained high imaging quality by improving the laser speckle contrast analysis method.^{20,38} As shown in Fig. 1(b), the system is made up of laser source, beam collimation and adjustment, photoelectric imaging, data collection, and image processing. The beam from the He-Ne laser illuminated the cranial window with an incident angle of about 30° after magnification and collimation. A series of speckle patterns were captured by a 12 bit charge coupled device (CCD) camera (Pixelfly qe, PCO; pixel size = $6.45 \times 6.45 \mu\text{m}$) for subsequent data processing. The CCD camera was attached to a stereomicroscope (Z16 APO, Leica; working distance 97 mm) with a magnification of $1.25\times$, consequently, the spatial resolution was estimated to be about $20 \mu\text{m}$. To guarantee accurate velocity measurement, the aperture diaphragm is well adjusted to ensure that the average speckle size is about two pixels, and the variable attenuator

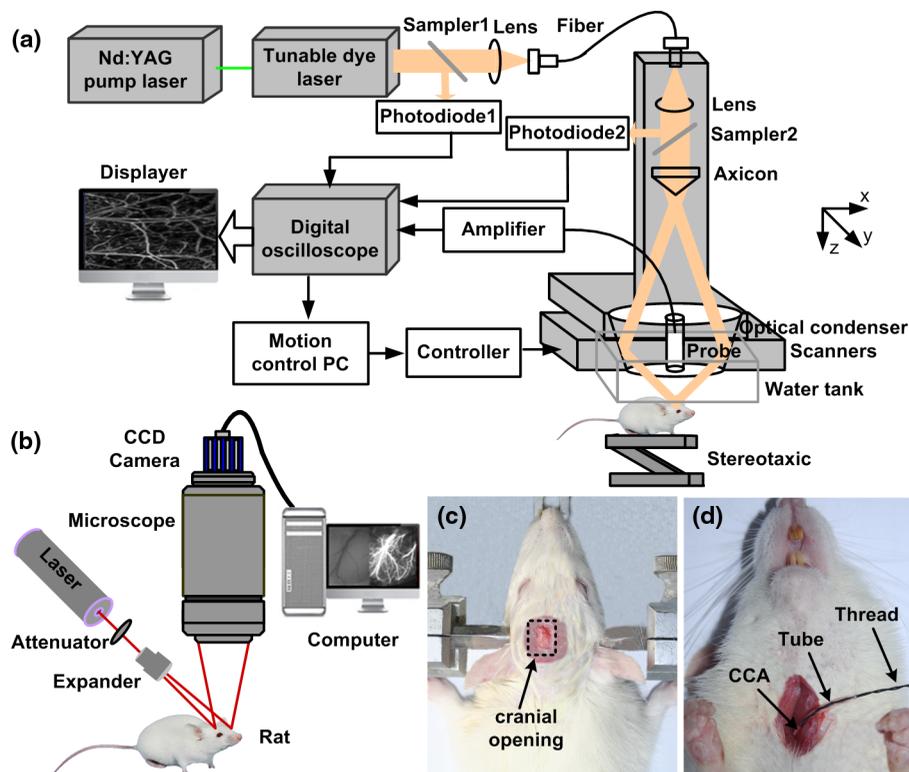

Fig. 1 Schematic of the experimental system and photographs of the animal model. (a) Schematic of the fPAM system and (b) the LSI system; and (c) the photograph of a rat with a cranial window and (d) the UCCA ligation of a rat.

is also well adjusted to ensure the light intensity matches the dynamic range of the CCD camera.

2.2 General Surgical Preparations

Male wistar rats ($n = 10$) weighting 200 to 250 g, obtained from Hubei center of disease control and prevention, were used in the experiments. All experimental procedures were performed according to the institutional animal care and use committee of Hubei province. The rats were intraperitoneally anesthetized with a mixture of α -chloralose and urethane, and an additional one-fifth of the initial dose was administrated per hour to maintain a state unresponsive to toe pinching. Body temperature of the rats was kept constant at $37 \pm 0.5^\circ\text{C}$ by utilizing a feedback-controlled heating pad. Left femoral artery was cannulated for continuous measurement of arterial pressure and blood gases. The anesthetized rat was placed in a stereotaxic apparatus. A midline scalp incision was made, and then an about $4 \times 5 \text{ mm}^2$ cranial window at 3.5 mm lateral to and 3.5 mm posterior to the bregma was made with intact dura using a high speed dental drill. Normal saline was used to bath the skull for cooling during drilling. The cranial window was bathed with artificial cerebrospinal fluid to maintain physiological environment of brain and prevent cortex from drying. The photograph of a rat with a cranial window is shown in Fig. 1(c).

2.3 CCA Ligation

After the craniotomy, the rat was allowed to rest for 30 min. Then, the ipsilateral CCA ligation was performed. Since a fast occlusion and recanalization of CCA *in situ* is needed in the experiments, the common ligation method is not adaptive. Therefore, we utilized a special method to realize the ligation quickly and recovery simply. After a midline cervical incision, the UCCA was exposed and freed from its sheath and vagus nerve, which was carefully separated and maintained. A 4-0 silk suture was placed around the exposed UCCA, and the two ends of the suture were both pulled through a transparent silicone tube with an inner diameter of 0.8 mm and a length of 2 cm. When performing the ligation, draw the suture until the CCA is pulled into the tube for about 2 mm. Thus, the blood flow in the UCCA to ipsilateral brain was interrupted due to the stress of the tube and the pulled suture. When the CCA was completely occluded, we find that the part of CCA in the tube turned white, as shown in Fig. 1(d). After the occlusion, the tube was pulled back from the CCA for recanalization. To conduct occlusion and recanalization quickly and to avoid damage to the vessels, the tube and the suture were lubricated.

2.4 Experimental Protocol

In each trial, the craniotomy and the ipsilateral CCA isolation in a rat was randomly arranged. Then, after a stabilization period of 30 min, the LSI and fPAM were performed, respectively. The rat was placed in a stereotaxic apparatus, LSI started at 5 min before the UCCA ligation, as a base level, and continued for 2 to -3 min after the ligation. When LSI was completed, the blood flow was restored immediately by release the ligation. After a recovery period of about 2 h, fPAM was performed. Firstly, structural images of the cortex blood vessels were obtained by a two dimension (2-D) single wavelength (584 nm) scan. Then, several blood vessels were selected to perform dual wavelength continuous b-scans for functional monitoring, the observed

time points was set as same as the experiments with LSI. In our studies, the scanning step was $30 \mu\text{m}$. Although statistical error is reduced by arranging the LSI and fPAM observation of the same rat in a random order, the time interval of the observations should be the same to guarantee the validity and reproducibility of changes of the parameters.

2.5 Image Analysis

Photoacoustic imaging, which images the distribution of optical energy deposition (or optical absorption distribution) in tissue based on the detection of ultrasonic wave induced by absorption of pulsed laser energy, presents intrinsic physiologic specific absorption of tissues.^{28,39} In this paper, the maximum-amplitude projection (MAP) along the z axis was used for 2-D image reconstruction. For functional parameter monitoring, a series of continuous images were acquired by sequential dual-wavelength line scanning of the same selected blood vessels. Before calculating the SO_2 value, the threshold method was applied to the MAP image to eliminate the pixels with low signal-to-noise ratio. The threshold was selected as the intensity of the half-maximum of the chosen vessels, and then the pointwise SO_2 value was calculated with the multi-wavelength method. Consequently, the SO_2 value of each vessel was defined as the average value of SO_2 located in this vessel. Here, we describe the multi-wavelength method for SO_2 calculation simply. In brief, when oxyhemoglobin (HbO_2) and deoxyhemoglobin (HbR) are treated as the dominant absorbing compounds in blood, the SO_2 image could be calculated using least-squares fitting as:³⁴

$$\text{SO}_2(x,y,z) = \frac{[\text{HbO}_2]_{(x,y,z)}}{[\text{HbO}_2]_{(x,y,z)} + [\text{HbR}]_{(x,y,z)}}, \quad (1)$$

where

$$\begin{bmatrix} [\text{HbR}] \\ [\text{HbO}_2] \end{bmatrix}_{(x,y,z)} = (M^T M)^{-1} M^T \Phi(x, y, z) K, \quad (2)$$

where

$$M = \begin{bmatrix} \varepsilon_{\text{HbR}}(\lambda_1) & \varepsilon_{\text{HbO}_2}(\lambda_1) \\ \vdots & \vdots \\ \varepsilon_{\text{HbR}}(\lambda_n) & \varepsilon_{\text{HbO}_2}(\lambda_n) \end{bmatrix}, \quad \Phi(x, y, z) = \begin{bmatrix} \phi(\lambda_1, x, y, z) \\ \vdots \\ \phi(\lambda_n, x, y, z) \end{bmatrix}.$$

Here, $[\text{HbR}]$ and $[\text{HbO}_2]$ are the concentrations of HbR and HbO_2 , respectively. K is the proportionality coefficient, and $\varepsilon_{\text{HbR}}(\lambda_i)$ and $\varepsilon_{\text{HbO}_2}(\lambda_i)$ are the molar extinction coefficients ($\text{cm}^{-1} M^{-1}$) of the two forms of hemoglobin at wavelength λ_i , respectively. $\phi(\lambda_i, x, y, z)$ is the collected photoacoustic signal with wavelength λ_i . The wavelengths of 576 and 584 nm were selected for dual wavelength continuous line scans for SO_2 calculation. The HbT value of each vessel was calculated from single-wavelength line scan at 584 nm for it is an isosbestic wavelength of HbO_2 and HbR. Before calculating the HbT value, the same threshold method was used as it is applied in SO_2 calculation to define the pixels included for calculation of the HbT value of each vessel. The HbT value of each pixel included in the chosen vessel was defined as the intensity of the MAP image at 584 nm. Consequently, the HbT value of each vessel was defined as the average value of HbT located in this vessel. The SO_2 or HbT value of each rat was achieved by averaging the SO_2 or HbT value of the chosen vessels.

LSI is an optical technique for the imaging of blood flow velocity. The relative flow velocity is calculated from laser speckle contrast, which is defined as a ratio of standard error and mean amplitude of optical intensity of the speckle pattern. The speckle pattern is formed by interference of diffused laser and is modulated by moving particles.^{20,38,40} The laser speckle temporal contrast analysis method was used to achieve high spatial resolution. A velocity image was derived from a speckle contrast image, which was calculated from 50 continuously captured frames of original laser speckle patterns. To achieve fast blood flow visualization, the graphics processing unit was used to accelerate the calculations.⁴¹ To maintain high temporal resolution, a sliding window along the time sequences of the original speckle patterns was applied to achieve the velocity images. Each original speckle pattern with index i had its corresponding velocity image, which was acquired from a series of speckle patterns with the indices $i - 24, \dots, i, \dots, i + 25$ from N speckle patterns. The velocity images were displayed in real time, and the frame rate of velocity image was 20 fps. In practical measurements, we applied a time interval of 2 s to save and display the data of the velocity image. Thus, the temporal resolution of the velocity image was 2 s in our measurements. The CBF value of each vessel was calculated by averaging the velocity in the selected area of the chosen vessel, and the CBF value of each rat was achieved by averaging the CBF value of the chosen vessels.

In functional parameter measurements, about three or four micro veins with diameters ranging from about 20 to 100 μm in the partial cranial window were selected for observation according to the anatomic structure and blood flow velocity of brain blood vessels. Before calculating the time profiles of the parameters, the MAP image from PAM has been spatially co-registered with the LSI image using control point registration method based on the global affine transformation model, and the corresponding bifurcations of the same vessel in two images are usually selected as control point pairs. All the average base value of each parameter of a rat before occlusion was set to 100%, and the values of each parameter of a rat after occlusion were normalized by its base value in percent. The final dynamic profile of each parameter was averaged from all the rats in the experiments over the time. All the changed values were presented as mean \pm SEM. The paired t -test was used to determine significant differences of each parameter at a given second compared to its basal level.

3 Results

3.1 LSI and PAM of Rat Vasculature in the Cerebral Cortex

Figure 2 shows LSI image and 2D PAM image of blood vessels in the same region of a rat partial brain cortex. Although the contrast mechanism is different, LSI and

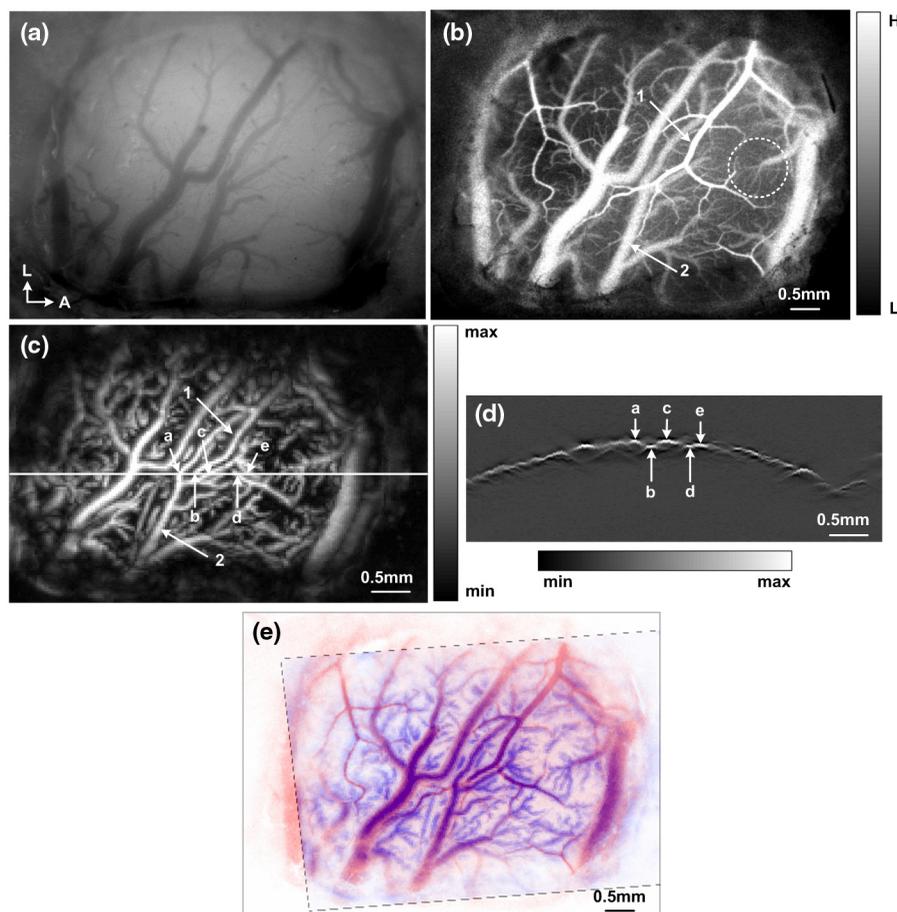

Fig. 2 LSI and PAM image of rat partial brain cortex and the registered image of the two images. (a) Whitelight picture of the cortex, (b) LSI image of the cortex, (c) PAM image of the cortex, (d) photoacoustic section image at the location indicated by solid line in (c), and (e) the superimposition of the spatial registered PAM image on the LSI image (A, anterior; M, medial; H, high; L, low).

PAM both can exhibit the structure of blood vessels in brain cortex explicitly with high spatial resolution. Figure 2(a) is a whitelight picture of the rat brain cortex, Fig. 2(b) shows the velocity image of the brain cortex with LSI. Because LSI is based on scattering properties of the moving scatterers in brain cortex, the structural image of the blood vessels in cortex can be obtained with good contrast by utilizing the velocity discrepancy of the scattered particles in blood vessels and surrounding brain tissue. Figure 2(c) shows the 2D PAM image of the cortex with laser wavelength of 584 nm. The structural imaging of cortex vasculature is achieved with high contrast due to the high optical absorption contrast between blood vessels and the surrounding brain tissues. As shown in Fig. 2(a)–2(c), the structural images of the brain cortex vasculature in LSI and fPAM agree well with the whitelight picture. Therefore, LSI and fPAM both have the ability to image the brain cortex vasculature with good quality, and it is the base of functional imaging by combing these two imaging techniques.

As shown in Fig. 2(b), the cortex arteries with relatively high CBF velocity were imaged with high contrast, while the veins were imaged with relatively low contrast. It demonstrates that LSI has an advantage on imaging the arteries even if their calibers are much smaller than the veins. According to the difference of blood flow velocity of the vessels and their directions and calibers, one can differentiate the arterial branches from the venous ones for further functional imaging detection. In Fig. 2(b), we can identify the vessel with the arrow label of “1” to be an artery branch and the vessel with the arrow label of “2” to be a vein branch. Compared with LSI, the artery labeled with “1” and the vein labeled with “2” both have high contrast in PAM in Fig. 2(c), and both have a high signal-to-noise ratio (SNR) of about 30 dB. The small veins in the region with the label of dotted circle in Fig. 2(b) were imaged with low contrast, the detailed branches of the vessels could be hardly identified; while the corresponding PAM image in Fig. 2(c) shows the branches clearly.

Comparing Fig. 2(b) with Fig. 2(c), there is a lack of depth information in the LSI image, while partial depth information of the cortex vasculature can be identified from the 2D PAM image. For example, we may make a mistake of considering that the artery with the label of “1” is located above the vein with the label of “2” in LSI image, but in fact, the artery goes through beneath the vein in PAM image. The depth locations of the vessels could be well identified in photoacoustic section image in Fig. 2(d), which is a b-scan image at the location indicated by the solid line in Fig. 2(c). As shown in Fig. 2(d), the blood vessels with the label of “a,” “c,” and “e” are the branches of the vein labeled with “2,” and the vessels with the label of “b” and “d” are the branches of the artery labeled with “1,” it can be clearly seen that the vein is above the artery at the location imaged.

As shown in Fig. 2(e), the PAM image of the cortex vasculature after image registration using the LSI image as the reference is superimposed on the LSI image. From Fig. 2(e), the following are indicated: Firstly, images of the cerebral cortex vasculature using the two imaging techniques agree well. Secondly, fPAM and LSI complementarily provide complete 2D structural information about cortex vasculature, the superimposed image exhibits more structural information than the single image modality. Especially at the locations where the vessels seems to be superposed in the 2D images, such as the “superpositions” of the artery “1” and the vein “2,” the depth locations are clearly described.

3.2 Dynamic Monitoring of CBF, SO_2 and HbT in Rat Transient Cerebral Hypoperfusion

The exemplar blood vessels selected in LSI and PAM image of a rat brain cortex for monitoring of the functional parameters in transient cerebral hypoperfusion are shown in Fig. 3. The LSI image of the cortex is shown in Fig. 3(a), the 2D PAM image of the corresponding region indicated by dashed rectangle in Fig. 3(a) is shown in Fig. 3(b). The continuous photoacoustic b-scan imaging was performed at the location indicated by a dotted line in Fig. 3(b), the corresponding section image was shown in Fig. 3(c). The venous blood vessels with the label of “V1,” “V2,” and “V3” in Fig. 3(b) were selected for continuous dual wavelength fPAM according to the method mentioned above, in order to monitor the changes of SO_2 and HbT in these vessels before and after UCCA ligation. The change of CBF was calculated from these blood vessels in the corresponding LSI image. It is worth noting that we conduct image registration of PAM and LSI before the calculation. The section images of the selected vessels labeled in Fig. 3(b) are shown in Fig. 3(c) with the same labels. Here, the different depth locations of the vessels are clearly described, and several deeper blood vessels labeled with dotted arrow are also shown in Fig. 3(c), while they could not be found in LSI image. Moreover, these deeper blood vessels are also almost invisible in 2D PAM,

Fig. 3 The exemplar blood vessels selected in LSI and PAM image of a rat brain cortex for dynamic imaging monitoring. (a) LSI image of the brain cortex, (b) 2D PAM image of the corresponding region in cortex indicated by dashed rectangle in (a), and (c) b-scan PAM image at the location indicated by dotted line in (b). The blood vessels with the label of “V1,” “V2,” and “V3” are the selected vessels for functional monitoring.

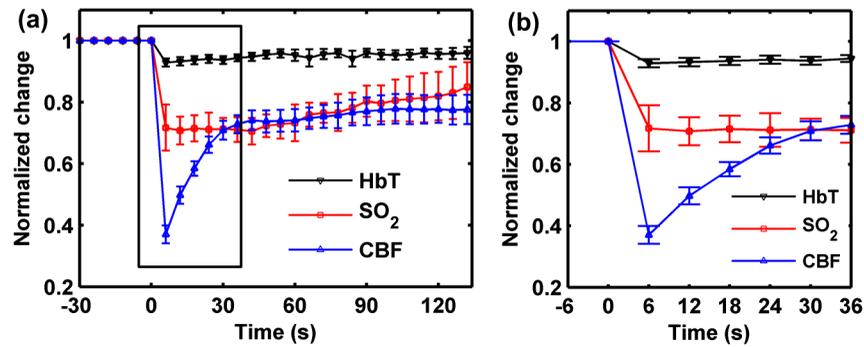

Fig. 4 Dynamic monitoring of CBF, SO₂, and HbT in rat brain transient hypoperfusion. (a) Average time courses of the three parameters before and after UCCA occlusion, and (b) the expand profiles indicated by rectangle in (a). “0” is the ligation time point.

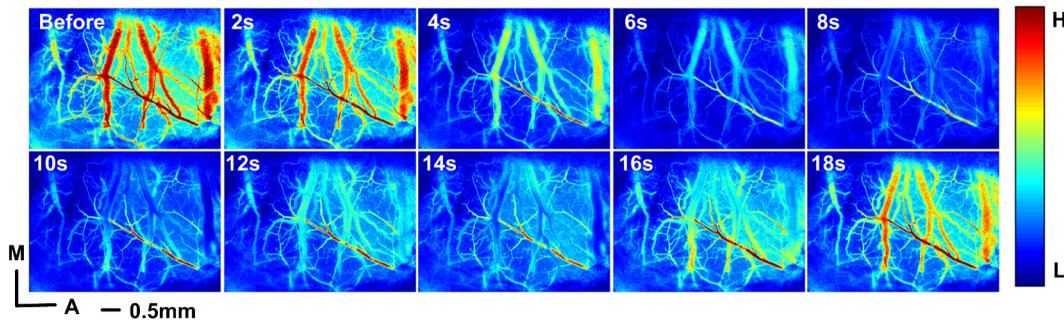

Fig. 5 Exemplar time serial 2D laser speckle velocity images in a rat before and after UCCA ligation.

also suggesting that the section imaging in depth direction is very essential.

Figure 4 presents the dynamic changes of CBF, HbT, and SO₂ in micro veins in ipsilateral cortex after UCCA ligation from ten rats. The parameters of each rat after ligation were normalized by their baseline values. As shown in Fig. 4(a), the rapid changes of all the parameters occurred in about 30 s after UCCA ligation, which were indicated by a rectangle, and the expanded profiles were shown in Fig. 4(b). As shown in Fig. 4(b), CBF decreased abruptly to $37 \pm 3\%$ ($p < 0.001$) of base level in 6 s after ligation, then recovered rapidly to $71 \pm 3\%$ in the next 30 s; SO₂ dropped to $72 \pm 7\%$ ($p < 0.005$) of base level in 6 s after ligation, then fluctuated around this level in the next 30 s; HbT also presented a little decrease to $93 \pm 2\%$ ($p < 0.001$) of base level in 6 s after ligation, then recovered slowly. From Fig. 4(a), we can see that the parameters all came back over time after a transient decrease. CBF went up slowly after a rapid recovery to $71 \pm 3\%$ of baseline; an apparent recovery tendency in SO₂ was found at about 40 s after the decrease; HbT slowly recovered to $95 \pm 2\%$ of baseline in about 60 s after the decline, and then fluctuated to baseline level. In short, right after UCCA ligation, CBF decreased very much, SO₂ decreased less and HbT decreased the least. Furthermore, the responses to UCCA occlusion in the parameters were different: there was an immediate recovery after an abrupt drop in CBF right after the occlusion; while there was a period of fluctuation after decrease in SO₂ after the occlusion; HbT presented a little decrease right after UCCA ligation and an immediate increase with small magnitude after the occlusion. In summary, the recovery of SO₂ was lagged behind the recovery of CBF after decrease, and the temporal profile of HbT was similar to that of CBF, except that

the magnitude of decrease of CBF was greater than that of HbT.

The time profiles in Fig. 4 represent hemodynamic responses and changes in blood oxygenation level in ipsilateral cerebral cortex induced by UCCA occlusion in rats. As seen in Fig. 4, the changes of CBF were much greater than the others. The abrupt decrease and rapid recovery made it a transient hypoperfusion status in the brain cortex. Figure 5 shows an exemplar response of CBF in a rat before and after the UCCA ligation. The time serial velocity images reflect the temporal and spatial cerebral cortex blood velocity responses to transient cerebral hypoperfusion. As shown in Fig. 5, the blood velocity in the ipsilateral partial cerebral cortex decreased to the minimum level at 6 to 8 s after ligation, then recovered to a relative high level in several seconds.

4 Discussion

The results shown in Figs. 2 and 3 illuminate that LSI and fPAM both have the ability to image the cerebral cortex blood vessels with high spatial resolution, and each has advantages over the other one, so they could complement each other for high quality cortex vessel image. LSI has the capacity to distinguish fine artery branches, while fPAM provides depth section images of blood vessels with high and homogenous contrast. Therefore, the completed structural information of cortex blood vessels, including the fine branches of the vessels, recognition of artery and vein and the 3-D spatial locations of the vessels, could be obtained by combining the two image techniques. Due to the high spatial resolution, a single micro blood vessel can be located precisely, and the minor structural anomalies indicating the early pathological changes of brain tissue could be discovered.

From Fig. 4, we can conclude that the complete information about hemodynamic responses and oxygen metabolism changes of the cerebral cortex induced by transient cerebral hypoperfusion could be obtained by using the two techniques with high temporal resolution. Some groups have reported a decrease of CBF in ipsilateral cortex after UCCA ligation in rats. For example, Busch et al. have found that CBF in ipsilateral cortex decreased to 55% of base level after UCCA ligation in rat using LDF.¹³ Livnat et al. have also found a falling of CBF in ipsilateral cortex to about 72% of base level after UCCA ligation in rats by LDF.¹⁴ Our data reveal that CBF decrease to 37% of base level at 6 s after the ligation and rapidly restore to 71% in 30 s. It is worth noting that the earlier changes of CBF are detected in our system compared to the results mentioned above. Comparing their results at different time points with ours, the data are generally agree, except that the magnitude of decrease in our observation is slightly greater. The reason for this discrepancy may be that we are looking at single micro venous vessels with higher resolution, while LDF measures average CBF in small regions of the cortex.

A study using near infrared spectroscopy (NIRS) by Wiernsperger et al. shows a reduction in blood volume and also a decrease in hemoglobin saturation in rat ipsilateral cortex after UCCA ligation.¹⁶ Another study using DOT by Bluestone et al. suggests that the cerebral HbT (or blood volume) and hemoglobin oxygenation both decrease immediately after UCCA occlusion in rats, and then recover to the base level over time.¹⁷ There are some differences between their results. For instance, in Wiernsperger's study, no recovery procedure in blood volume and hemoglobin saturation was observed in 5 min after clamping UCCA, while Bluestone discovered apparent recovery in these parameters in 60 s after UCCA occlusion. In addition, the decrease in blood volume is greater than the one in hemoglobin saturation in Wiernsperger's study, while it is opposite in Bluestone's study. The possible reasons for these discrepancies may be technique diversity and the different detection regions in the cerebral cortex. Our results agree with Bluestone's study on the issues mentioned above, moreover, we have found that the recovery in hemoglobin saturation delays to the one in blood volume after the occlusion, it is the same phenomenon observed in Bluestone's study. In addition, the decrease in HbT and hemoglobin oxygenation in our study is a little bigger than the ones in the previous reports mentioned above. The reasons may be as follows. Firstly, fPAM has the ability to locate a single cerebral micro blood vessel with high spatial resolution instead of a region of several millimeters in NIRS or DOT. Furthermore, we focus on the observation of micro veins instead of the average of the arteries and the veins. Secondly, since photoacoustic imaging is based on high optical absorption contrast between blood vessels and surrounding tissues, it has high sensitivity and specificity in detection of blood vessels.^{28,29,42} Finally, we monitor the SO_2 change in blood, which describes the blood oxygenation levels directly compared with the monitoring of HbO, HbR, or $\Delta O.D.$ in blood. Here, $\Delta O.D.$ is defined as $\log_{10}(I_0/I)$, and represents change in optical density from the initial baseline. Where, I_0 and I are the original light signal intensity and the intensity resulting from surgical manipulations, respectively.¹⁶

The time courses of the parameters in Fig. 4 also shows the relations between the changes in CBF, SO_2 , and HbT, which illustrate the associated information between hemodynamic response and oxygen metabolism occurred in transient cerebral

hypoperfusion in rats. The results show that: First, with a great reduction in CBF, there is a relatively small decline in HbT and a moderate decrease in SO_2 . It is similar to the previous report in acute focal cerebral ischemia in mice by Jones.¹⁸ Second, the response velocity and the variation trend in CBF are similar to the ones in HbT after UCCA occlusion, a similar relation has been found in Jones's study.¹⁸ Third, the response in SO_2 delays to the one in HbT after the occlusion, especially in the recovery phase, this is in accordance with the result in Bluestone's study in rats.¹⁷ With a dramatic reduction in CBF, HbT decreases relatively little in the initial 6 s after UCCA occlusion, suggesting either no alteration in cerebral vascular caliber or slight vasoconstriction occurred in the initial several seconds after occlusion.^{18,43} Because of a large reduction in CBF, blood spends more time passing through the capillary bed and is deoxygenated, which results in a reduction of SO_2 in the veins. Simultaneously, because of an abrupt reduction in blood oxygen supply, the brain tissue is in a hypoxia status, so the quick cerebral hemodynamic responses occur subsequently.^{44,45} Due to autoregulation mechanism, such as vasodilatation and establishment of collateral circulation, etc., CBF restores fast as a result. The blood oxygen supply restores with the rapid restoration of CBF to alleviate brain tissue anoxia, not until CBF restores to a relatively high level does venous SO_2 present an apparent recovery. Therefore, the recovery in venous SO_2 is later than the one in CBF after occlusion. In addition, HbT in veins has little decline in the period of transient cerebral hypoperfusion, which agrees with the previous study.¹⁷ The reasons may be cerebrovascular reserve capacity and establishment of collateral circulation, etc. On the whole, the change pattern of these parameters and their correlation information represent the characteristics about hemodynamic response and oxygen metabolism change of transient cerebral hypoperfusion. Identifying early abnormal changes in the cerebrovascular diseases correlated with hypoperfusion is of great significance.

The time serial LSI images in Fig. 5 display the spatio-temporal cerebral cortex blood velocity responses to transient cerebral hypoperfusion in a rat. The blood velocity decreased to the minimum at 6 to 8 s after occlusion, due to the fast collateral circulation rebuilding or other autoregulation effects, it restored to a relatively high level rapidly. The collateral blood mainly derives from the circle of Willis: the anterior cerebral artery in frontal part of the Willis circle, and the posterior cerebral artery and the posterior communicating artery in the posterior part of Willis circle.⁴⁶⁻⁴⁸ The results manifest the rapid hemodynamic responses of ipsilateral cortex to UCCA occlusion in rats.

The current data acquisition time for a 0.9 mm wide single wavelength PAM B-scan image with a scan step of 30 μm is about 1 s, and a dual wavelength fPAM image of the same size needs 6 s, including the time for wavelength changing of the dye laser and the time for scanning. That is, the time resolution for our current fPAM monitoring is 6 s. If we improve the repeat frequency of the laser from 30 Hz to 1 KHz, the same size of B-scan image will take about several tens milliseconds,⁴⁹ but the improvement of time resolution of multiple wavelength fPAM is still subjected to the time assumption for tuning laser wavelength. Besides high time resolution, high spatial resolution and the capacity of 3D image make our method especially preponderant in early detection of cerebral hypoperfusion. Other potential applications in cerebrovascular

diseases are immeasurable, such as intraoperative monitoring and post-treatment therapeutic efficacy evaluation in brain vascular malformations or brain aneurysm,⁵⁰ guidance for precise excision of the micro infarct tissues in brain ischemia, etc.⁵¹

Although all the measurements are from the cerebral cortex, many studies manifest that there are significant changes in blood velocity and oxygen metabolism in cerebral cortex induced by cerebral hypoperfusion.^{7,12,52,53} The experimental results demonstrate that the early complete detection of the cerebral hypoperfusion could be realized by using LSI and fPAM, and it is a promising method to distinguish the potential patients who are suffering from brain diseases related to hypoperfusion or ischemia. Thus, damage caused by brain hypoperfusion would be prevented if the timely treatments are conducted. Nevertheless, because of the setup difference between LSI and fPAM, the multiple physiological information about the brain cortex can't yet be fused into one image for simple and precise detection. We will improve our systems and integrate the two imaging techniques together to realize automatic spatial-temporal registration and multiple information fusion in the future.

5 Conclusion

We have successfully performed a multi-parameter and 3-D image monitoring of transient cerebral hypoperfusion in rats with high spatio-temporal resolution using fPAM and LSI. Combined, the two image techniques allows for complete monitoring of information about hemodynamic responses and oxygen metabolism changes in the cerebral cortex. It has been verified that the method has the ability to detect cerebral hypoperfusion in the early stages by using transient cerebral hypoperfusion models in rats through UCCA occlusion. Therefore, the prevention of damage to brain tissue and brain dysfunction caused by hypoperfusion would be possible using the method, and prevention of ischemia stroke, AD, and VD would also be possible in a certain degree. As a complement to the existing imaging strategy, it holds the potential to serve as a favorable method for studying cerebrovascular diseases related to hypoperfusion in animal models and early detection of cerebral hypoperfusion clinically.

Acknowledgments

This work was supported by the Science Fund for Creative Research Group (Grant No. 61121004), Specific International Scientific Cooperation (Grant No. 2010DFR30820), and the National Science Foundation of China (Grant No. 61078072).

References

1. M. Shibata et al., "Selective impairment of working memory in a mouse model of chronic cerebral hypoperfusion," *Stroke* **38**(10), 2826–2832 (2007).
2. J. Kawamura et al., "Leukoaraiosis correlates with cerebral hypoperfusion in vascular dementia," *Stroke* **22**(5), 609–614 (1991).
3. C. Sarti et al., "Persistent impairment of gait performances and working memory after bilateral common carotid artery occlusion in the adult Wistar rat," *Behav. Brain Res.* **136**(1), 13–20 (2002).
4. M. Shibata et al., "White matter lesions and glial activation in a novel mouse model of chronic cerebral hypoperfusion," *Stroke* **35**(11), 2598–2603 (2004).
5. J. E. Kim et al., "Cognitive dysfunction in 16 patients with carotid stenosis: detailed neuropsychological findings," *J. Clin. Neurol.* **3**(1), 9–17 (2007).

6. D. Lavinsky et al., "Chronic bilateral common carotid artery occlusion: a model for ocular ischemic syndrome in the rat," *Graefes Arch. Clin. Exp. Ophthalmol.* **244**(2), 199–204 (2006).
7. O. C. Suter et al., "Cerebral hypoperfusion generates cortical watershed microinfarcts in Alzheimer disease," *Stroke* **33**(8), 1986–1992 (2002).
8. L. R. Caplan et al., "Is hypoperfusion an important cause of strokes? If so, how?," *Cerebrovasc. Dis.* **21**(3), 145–153 (2006).
9. A. Ruitenberg et al., "Cerebral hypoperfusion and clinical onset of dementia: the Rotterdam study," *Ann. Neurol.* **57**(6), 789–794 (2005).
10. E. Farkas, P. G. M. Luiten, and F. Bari, "Permanent, bilateral common carotid artery occlusion in the rat: a model for chronic cerebral hypoperfusion-related neurodegenerative diseases," *Brain Res. Rev.* **54**(1), 162–180 (2007).
11. G. D. Ley, J. B. Nshimyumuremyi, and I. Leusen, "Hemispheric blood flow in the rat after unilateral common carotid occlusion: evolution with time," *Stroke* **16**(1), 69–73 (1985).
12. T. Otori et al., "Long-term measurement of cerebral blood flow and metabolism in a rat chronic hypoperfusion model," *Clin. Exp. Pharmacol. Physiol.* **30**(4), 266–272 (2003).
13. H. J. Busch et al., "Arteriogenesis in hypoperfused rat brain," *J. Cerebr. Blood Flow Metab.* **23**(5), 621–628 (2003).
14. A. Livnat, E. Barbiro-Michaely, and A. Mayevsaky, "Mitochondrial function and cerebral blood flow responses under unilateral carotid occlusion in rats," *Proc. SPIE* **7180**, 718003 (2009).
15. S. Fantini et al., "Non-invasive optical monitoring of the newborn piglet brain using continuous-wave and frequency-domain spectroscopy," *Phys. Med. Biol.* **44**(6), 1543–1563 (1999).
16. N. Wiernsperger, A. L. Sylvia, and F. F. Jobsis, "Incomplete transient ischemia: a non-destructive evaluation of *in vivo* cerebral metabolism and hemodynamics in rat brain," *Stroke* **12**(6), 864–868 (1981).
17. A. Y. Bluestone et al., "Three-dimensional optical tomographic brain imaging in small animals, part 2: unilateral carotid occlusion," *J. Biomed. Opt.* **9**(5), 1063–1073 (2004).
18. P. B. Jones et al., "Simultaneous multispectral reflectance imaging and laser speckle flowmetry of cerebral blood flow and oxygen metabolism in focal cerebral ischemia," *J. Biomed. Opt.* **13**(4), 044007 (2008).
19. J. Smith, S. Bricker, and B. Putnam, "Tissue oxygen saturation predicts the need for early blood transfusion in trauma patients," *Am. Surgeon* **74**(10), 1006–1011 (2008).
20. P. C. Li et al., "Imaging cerebral blood flow through the intact rat skull with temporal laser speckle imaging," *Opt. Lett.* **31**(12), 1824–1826 (2006).
21. H. Y. Cheng et al., "Modified laser speckle imaging method with improved spatial resolution," *J. Biomed. Opt.* **8**(3), 559–564 (2003).
22. A. K. Dunn et al., "Dynamic imaging of cerebral blood flow using laser speckle," *J. Cerebr. Blood Flow Metab.* **21**(3), 195–201 (2001).
23. C. Ayata et al., "Laser speckle flowmetry for the study of cerebrovascular physiology in normal and ischemic mouse cortex," *J. Cerebr. Blood Flow Metab.* **24**(7), 744–755 (2004).
24. W. H. Luo et al., "A modified mini-stroke model with region-directed reperfusion in rat cortex," *J. Cerebr. Blood Flow Metab.* **28**(5), 973–983 (2008).
25. A. K. Dunn et al., "Spatial extent of oxygen metabolism and hemodynamic changes during functional activation of the rat somatosensory cortex," *Neuroimage* **27**(2), 279–290 (2005).
26. P. Miao et al., "Detecting cerebral arteries and veins: from large to small," *J. Innov. Opt. Health Sci.* **3**(1), 61–67 (2010).
27. W. H. Luo et al., "Tracing collateral circulation after ischemia in rat cortex by laser speckle imaging," *J. Innov. Opt. Health Sci.* **1**(2), 217–226 (2008).
28. H. F. Zhang et al., "Functional photoacoustic microscopy for high-resolution and noninvasive *in vivo* imaging," *Nat. Biotechnol.* **24**(7), 848–851 (2006).
29. X. Q. Yang et al., "High-resolution photoacoustic microscope for rat brain imaging *in vivo*," *Chin. Opt. Lett.* **8**(6), 609–611 (2010).
30. L. D. Liao et al., "Imaging brain hemodynamic changes during rat forepaw electrical stimulation using functional photoacoustic microscopy," *Neuroimage* **52**(2), 562–570 (2010).
31. S. Hu, K. Maslov, and L. V. Wang, "Optical-resolution photoacoustic microscopy for *in vivo* volumetric microvascular imaging in intact tissues," Chap 13 in *Handbook of Photonics for Biomedical Science*, V. V. Tuchin, Ed., pp. 361–375, CRC Press, Taylor & Francis Group, London (2010).

32. V. P. Zharov et al., "Photoacoustic flow cytometry: principle and application for real-time detection of circulating single nanoparticles, pathogens, and contrast dyes *in vivo*," *J. Biomed. Opt.* **12**(5), 051503 (2007).
33. E. I. Galanzha et al., "*In vivo* multispectral, multiparameter, photoacoustic lymph flow cytometry with natural cell focusing, label-free detection and multicolor nanoparticle probes," *Cytometry A* **73**(10), 884–894 (2008).
34. H. F. Zhang et al., "Imaging of hemoglobin oxygen saturation variations in single vessels *in vivo* using photoacoustic microscopy," *Appl. Phys. Lett.* **90**(5), 053901 (2007).
35. E. W. Stein, K. Maslov, and L. H. V. Wang, "Noninvasive, *in vivo* imaging of blood-oxygenation dynamics within the mouse brain using photoacoustic microscopy," *J. Biomed. Opt.* **14**(2), 020502 (2009).
36. I. Y. Petrova et al., "Optoacoustic monitoring of blood hemoglobin concentration: a pilot clinical study," *Opt. Lett.* **30**(13), 1677–1679 (2005).
37. Y. Y. Petrov et al., "Multiwavelength optoacoustic system for noninvasive monitoring of cerebral venous oxygenation: a pilot clinical test in the internal jugular vein," *Opt. Lett.* **31**(12), 1827–1829 (2006).
38. J. J. Qiu et al., "Spatiotemporal laser speckle contrast analysis for blood flow imaging with maximized speckle contrast," *J. Biomed. Opt.* **15**(1), 016003 (2010).
39. L. H. V. Wang, "Multiscale photoacoustic microscopy and computed tomography," *Nat. Photon.* **3**(9), 503–509 (2009).
40. H. Y. Cheng, Y. M. Yan, and T. Q. Duong, "Temporal statistical analysis of laser speckle images and its application to retinal blood-flow imaging," *Opt. Exp.* **16**(14), 10214–10219 (2008).
41. S. S. Liu, P. C. Li, and Q. M. Luo, "Fast blood flow visualization of high-resolution laser speckle imaging data using graphics processing unit," *Opt. Exp.* **16**(19), 14321–14329 (2008).
42. S. A. Ermilov et al., "Laser optoacoustic imaging system for detection of breast cancer," *J. Biomed. Opt.* **14**(2), 024007 (2009).
43. E. Farkas, F. Bari, and T. P. Obrenovitch, "Multi-modal imaging of anoxic depolarization and hemodynamic changes induced by cardiac arrest in the rat cerebral cortex," *Neuroimage* **51**(2), 734–742 (2010).
44. S. Hu, K. Maslov, and L. H. V. Wang, "Noninvasive label-free imaging of microhemodynamics by optical-resolution photoacoustic microscopy," *Opt. Exp.* **17**(9), 7688–7693 (2009).
45. C. Aalkjaer and H. Nilsson, "Vasomotion: cellular background for the oscillator and for the synchronization of smooth muscle cells," *Br. J. Pharmacol.* **144**(5), 605–616 (2005).
46. D. S. Liebeskind, "Collateral circulation," *Stroke* **34**(9), 2279–2284 (2003).
47. D. S. Liebeskind and L. H. Sansing, "Willisian collateralization," *Neurology* **63**(2), 344 (2004).
48. E. Farkas and P. G. M. Luiten, "Cerebral microvascular pathology in aging and Alzheimer's disease," *Prog. Neurobiol.* **64**(6), 575–611 (2001).
49. C. P. Favazza et al., "*In vivo* photoacoustic microscopy of human cutaneous microvasculature and a nevus," *J. Biomed. Opt.* **16**(1), 016015 (2011).
50. A. Raabe et al., "Laser Doppler imaging for intraoperative human brain mapping," *Neuroimage* **44**(4), 1284–1289 (2009).
51. N. S. Litofsky et al., "The use of lobectomy in the management of severe closed-head trauma," *Neurosurgery* **34**(4), 628–633 (1994).
52. H. Yao et al., "Cerebral blood flow and oxygen metabolism in patients with vascular dementia of the Binswanger type," *Stroke* **21**(12), 1694–1699 (1990).
53. S. Tak et al., "Quantitative analysis of hemodynamic and metabolic changes in subcortical vascular dementia using simultaneous near-infrared spectroscopy and fMRI measurements," *Neuroimage* **55**(1), 176–184 (2011).